Department of Oral Medicine and Radiology

SL.N O	NAME	AGE	DIAGNOSIS	IMAGE
1	Ashirvadappa	47/ M	Grade V OSMF	
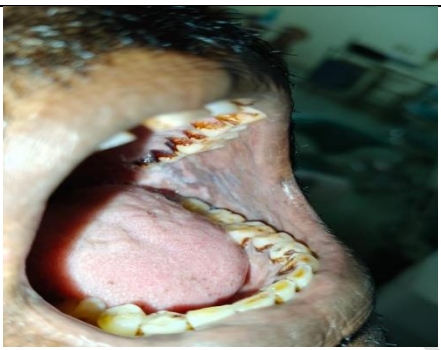

2	Venkatesh	23/ M	Chronic periapical abscess	
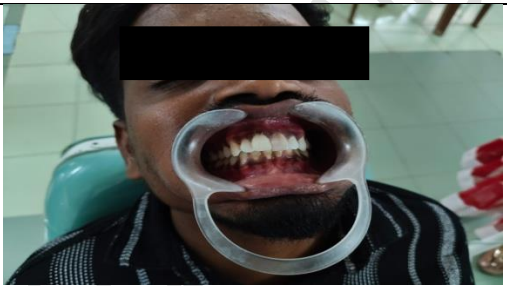

3	Sharada	60/ F	Lichenoid Reaction	
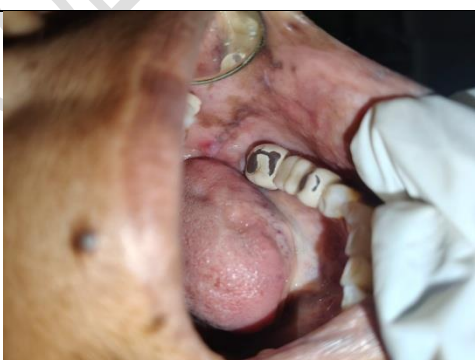

4	Meharumisa Begum	66/ F	Drug induced gingival enlargement	

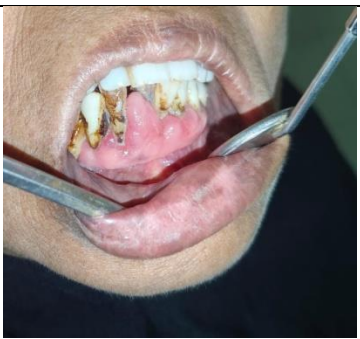

Department of Oral Medicine and Radiology

5	Wazeeya noori	30/ F	Irritational Fibroma	
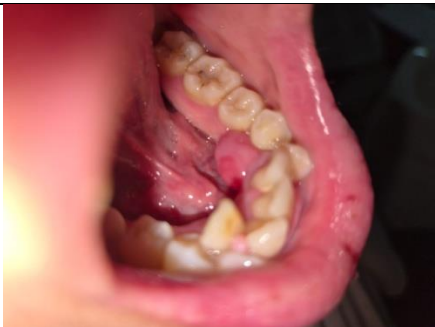

6	Nagamma	47/ F	Drug induced gingival enlargement	
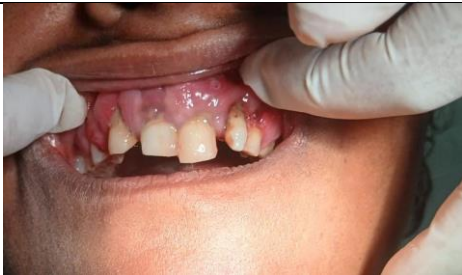

7	Syed Saifuddin	21/ M	Homogenous leukoplakia	
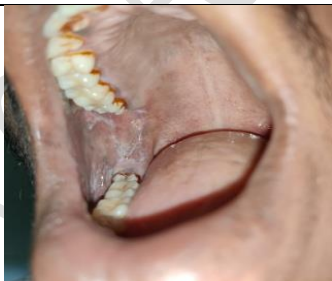

8	Rupali Dixit	33/ F	Incisive canal cyst	

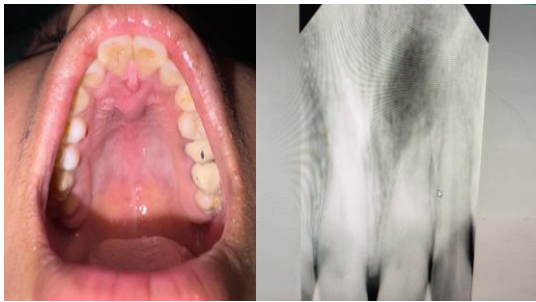

Department of Oral Medicine and Radiology

				
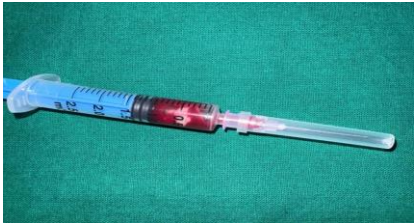

9	vinod	17/ m	Bilateral radicular cyst	 

				  
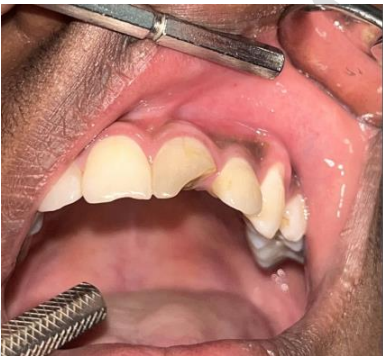

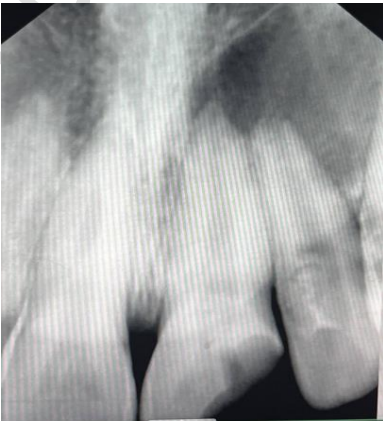

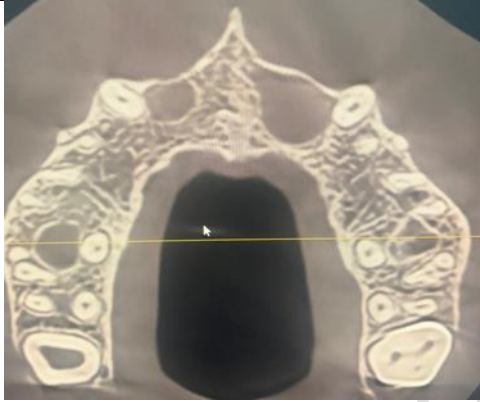

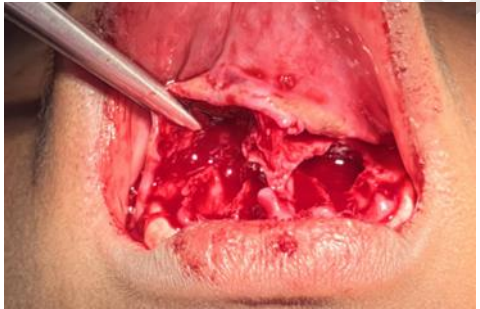

--	--	--	--	---